

International Scientific Committee of

Ozone Therapy
Tel/Fax (+34) 913515175. Cell Phone (+34) 669685429
Avenida Juan Andrés 60. Local 1 – Bajo Izquierdo 28035,
Madrid (Spain) info@isco3.org www.isco3.org

SOP: ISCO3/CLI/00/32

Version: 1 Date: 15/05/2016 Page 1 of 11

ISCO3/CLI/00/32 Tarsal Tunnel Syndrome

Index

1.	Title ISCO3/CLI/00/32 Tarsal Tunnel Syndrome	. 2
	1.1. Brief background	
	1.2. Purpose	. 2
	1.3. Scope	. 2
	1.4. Acronyms, abbreviations and definitions	. 2
2.	Responsibility	
	Etiology	
4.	Anatomy	. 3
	Diagnosis Consideration	
	Physical and complementary examinations	
	Evidences of ozone effect	
	Procedure	
	8.1 Indications	. 6
	8.2 Contraindications	. 6
	8.3 Recommended doses intervals	. 6
	8.4 Preliminary operations	
	8.5 Clinical evaluation	
	8.6 Main procedure	. 7
	8.7 Alternatives	
	8.8 Frequent side effects	. 7
	8.9 Patients Follow-up	
9.	Contingencies; Corrective Actions	. 8
1(). References	. 8
	10.1 SOP References	. 8
	10.2 Other References	. 8
11	. Documentation and Attachments	. 9
	11.1 List of recommended medical disposables	
	11.2 Proposal of Informed concert	
12	2. Change History	
	3. Document Records	



Tel/Fax (+34) 913515175. Cell Phone (+34) 669685429 Avenida Juan Andrés 60. Local 1 – Bajo Izquierdo 28035, Madrid (Spain) info@isco3.org www.isco3.org SOP: ISCO3/CLI/00/32

Version: 1

Date: 15/05/2016 Page 2 of 11

1. Title ISCO3/CLI/00/32 Tarsal Tunnel Syndrome

1.1. Brief background

The tarsal tunnel syndrome (TTS) is an extrinsic or intrinsic neuropathy of the foot, secondary to compression of the tibial nerve (TN) or one of its terminal branches (medial plantar nerve, Lateral plantar nerve, Medial calcaneus nerve) in the tarsal canal or channel Richet. The release thereof was first described by Keck and Lam in 1962. In the current nomenclature we speak of posterior and anterior tibial nerve, naming them as deep peroneal and tibial nerve. This disorder is less frequent and diagnosis is far more complex than that of carpal tunnel syndrome. The etiology of posteromedial tarsal tunnel syndrome varies and the disease may affect different regions and any of the nerve branches.²

1.2. Purpose

The purpose of this SOP is to describe the procedure to treat Tarsal Tunnel using infiltration of ozone.

1.3. Scope

This procedure specified the diagnosis, anatomical main aspects, infiltration technique, doses, volume of gas and frequency of application of ozone Tarsal Tunnel.

1.4. Acronyms, abbreviations and definitions

SOP	Standard Operation Procedure
MRI	Magnetic resonance imaging
TTS	Tarsal tunnel syndrome

TN Tibial nerve

US High-resolution ultrasound

2. Responsibility

Physician Clinical records registration

Assessment of the indication, contraindications

Request the informed consent and the privacy consent

Applications and monitoring

Recording all data on medical records

Prescription of investigations to assess the effectiveness of the treatment (e.g.

microbiology)

Reporting any late complications

Patient follow-up



Tel/Fax (+34) 913515175. Cell Phone (+34) 669685429 Avenida Juan Andrés 60. Local 1 – Bajo Izquierdo 28035, Madrid (Spain) info@isco3.org www.isco3.org SOP: ISCO3/CLI/00/32

Version: 1

Date: 15/05/2016 Page 3 of 11

Nurses Accommodate the patient

Preparation of the clinical procedure

Supervision of patients, and vital signs control (temperature and pressure)

Detects and alerts the doctor to anomalies due to possible reactions

Notification of possible complications.

3. Etiology

Tarsal tunnel syndrome occurs for numerous reasons; the frequency of the different etiologies varies in the literature and a compression element is detected between 60 % and 80 %. Tarsal tunnel syndrome may be caused by idiopathic conditions or for traumatic reasons (bone diseases, injuries to the ligament, thickening of the flexor retinaculum, hematoma, fibrosis, and iatrogenic damage to the nerves), tendon disorders (tendinopathy and flexor tenosynovitis), supernumerary muscles (accessory soleus muscle, medial fibulocalcaneal muscle, and particularly accessory flexor digitorum muscle) or muscle hypertrophy (abductor hallucis muscle or flexor hallucis muscle of the toes).

The syndrome may be caused also by bone disorders (talocrural and subastragalar arthritis and arthropathy with talocalcaneal synovitis and synostosis, sustentaculum tali, sequelae of fracture, change in static foot posture), expansive lesions (ganglion cysts, particularly epineural ganglions, soft tissue tumors including intracanal lipomas and tumors of the nerves), vascular disorders (kinking of the tibial artery, venous aneurysms, and varicose plantar veins particularly in the distal tarsal tunnel, which is commonly reported in the literature).²

One of the more elusive diagnostic considerations in heel pain is entrapment of first branch of the lateral plantar nerve (Baxter's nerve impingement). Baxter's nerve is a mixed sensory and motor nerve, providing motor innervation to the abductor digiti minimi (ADM) muscle. Baxter's nerve impingement can produce symptoms indistinguishable from plantar fasciitis.

4. Anatomy

The tarsal tunnel is a fibrous osseous tunnel situated posteriorly and inferiorly to the medial malleolus, and it presents a proximal and a distal floor. The proximal retromalleolar floor is limited by the flexor retinaculum and contains the flexor tendons, the posterior tibial tendon, the flexor digitorum longus, the flexor hallucis longus, and the tibial neurovascular bundle (Fig. 1, 2).



Tel/Fax (+34) 913515175. Cell Phone (+34) 669685429 Avenida Juan Andrés 60. Local 1 – Bajo Izquierdo 28035, Madrid (Spain) info@isco3.org www.isco3.org SOP: ISCO3/CLI/00/32

Version: 1 Date: 15/05/2016 Page 4 of 11

The distal floor is located below the malleolus, at the medial plantar side. It lies between the abductor hallucis muscle and its arch, which are located superficially, and the deep quadratus plantae muscle. The distal portion contains branches of the plantar vessels and tibial plantar nerves.

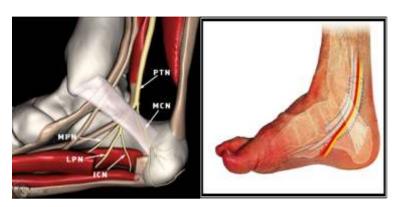

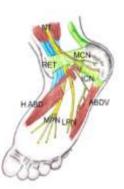

Fig. 1. Schematic anatomy of the tarsal tunnel located below the flexor retinaculum (RET) and under the abductor hallucis muscle (H ABD). The tibial nerve (NT) gives rise to a collateral branch, the medial calcaneal nerve (MCN), which is superficial, before it divides into two terminal branches: the medial plantar nerve (MPN) and the lateral plantar nerve (LPN). The inferior calcaneal nerve (ICN) also referred to as the motor branch to the abductor muscle of the fifth toe (ABD V) arises from the lateral plantar nerve at the level of division of the tibial nerve. It travels under the abductor hallucis muscle and under the arch.²

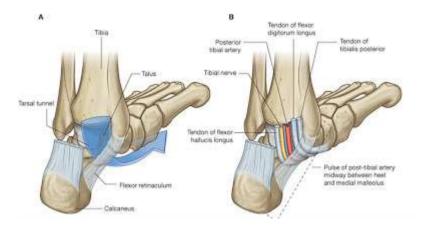

Fig. 2. Medial view of the ankle with the abductor hallucis partially removed depicting the posterior tibial nerve (PTN) branches. After giving off a small medial calcaneal nerve branch (MCN), the PTN bifurcates into the medial (MPN) and lateral (LPN) plantar nerves within the tarsal tunnel. The first branch of the LPN is **Baxter's nerve** also known as the inferior calcaneal nerve.



Tel/Fax (+34) 913515175. Cell Phone (+34) 669685429 Avenida Juan Andrés 60. Local 1 – Bajo Izquierdo 28035, Madrid (Spain) info@isco3.org www.isco3.org SOP: ISCO3/CLI/00/32

Version: 1

Date: 15/05/2016 Page 5 of 11

5. Diagnosis Consideration

Diagnosis is established on the basis of physical examination and can be confirmed by electro-physiological evidence. However, diagnostic imaging is always required to identify the site of compression. Magnetic resonance imaging (MRI) is a valid technique for assessing the peripheral nerves, including those in the tarsal tunnel, ^{3,4} but high-resolution ultrasound (US) is playing an increasingly important role in the study of the nerves thanks to several advantages.²

6. Physical and complementary examinations

Patients with this disorder present with pain, paresthesia, hypoesthesia, hyperesthesia, muscle cramps or numbness affecting the heel and/or the sole of the foot, and the symptoms may spread to the toes. The location of the symptoms may suggest which nerve branch is affected. Pain in the heel or ankle suggests that the medial calcaneal nerve and the motor branch abductor of the fifth toe are affected. Pain in the medial border of the foot and medial toes suggests that the medial plantar nerve is affected, whereas pain in the lateral border of the foot and the lateral toes suggests that the lateral plantar nerve is affected.³

These symptoms mainly occur while walking, during exercise, and at night when the patient is at rest. The movements of dorsiflexion and eversion of the foot can also cause the symptoms.⁴ The tunel sign may be detected using prolonged pressure or tapping with the probe. The symptoms can be reproduced by applying local compression using a tourniquet for the measurement of pressure, thereby increasing the local venous pressure and causing local ischemia.⁴ In severe cases, there may be motor involvement, such as loss of power during plantar or toe flexion.

Physical examination may also reveal a possible deformity of the foot such as varus or valgus deformity, which may cause pain while the patient is at rest and during walking due to stretching of the nerve.³ Tarsal tunnel syndrome is one of the most common causes of heel pain. If US imaging does not reveal a "classic" etiology, typically an inflammatory condition of the plantar fascia, the tarsal tunnel should be explored. The foot may also be affected by a combination of disorders involving the plantar fascia and the motor branch abductor of the fifth toe as this condition is the cause of 15–20 % of cases of heel and/or ankle pain in young patients.⁵

Electromyography is always carried out to evaluate the function of the nerves. However, a negative outcome does not exclude possible disorders. Electromyography furthermore allows detection of polyneuritis and radicular neuropathy. In posteromedial tarsal tunnel syndrome, the diagnostic procedure begins with a traditional X-ray examination for the detection of possible static foot disorders and bone injuries caused by fractures,



Tel/Fax (+34) 913515175. Cell Phone (+34) 669685429 Avenida Juan Andrés 60. Local 1 – Bajo Izquierdo 28035, Madrid (Spain) info@isco3.org www.isco3.org SOP: ISCO3/CLI/00/32

Version: 1

Date: 15/05/2016 Page 6 of 11

exostosis or talocalcaneal synostosis. The patient should be referred to MRI and US imaging only after X-ray examination.

7. Evidences of ozone effect

Level of evidence: Level B (according to the definition of Madrid Declaration ISCO3/QAU/01/03).

Evidence: Dr. López-Laserna Ruiz, Juan (Spain)¹ Since 1999 have treated 588 TTS, with systematically performed a thorough examination, studies Rx laden feet, and in cases not cured with injections of medical ozone (MO), EMG, ENG, NMR, etc. All patients have been treated by the same medical team and those who have been not cured of their symptoms with the infiltration of TTS (not associated pathologies) have been treated surgically.

The procedure consist in: infiltration of 2 % mepivacaine without epinephrine, wait for three minutes to inject 10 mL of medical ozone at concentration of 30 μ g/NmL. Cured by MO 490 infiltration TTS, 10% with the first, 30% with the second and 40% in the third. The remaining 20% were treated surgically.

Dr. Laserna have intervened 98 TTS in 84 patients. The results have been excellent in 80%, good in 18% and only in two patients he had bad results. The TTS is a common foot, the results with medical ozone infiltration lead to cure in 80% of cases. In the remaining patients either were performed surgical treatment with excellent results. ¹

8. Procedure

8.1 Indications

Tarsal tunnel syndrome.

8.2 Contraindications

Patients fit any of the contraindication to ozone therapy (ISCO3/QAU/01/03).

8.3 Recommended doses intervals

Concentrations of 30 µgN/mL with a volume of 2.5 mL per point. Three sessions are required (one every 15 days).¹



Tel/Fax (+34) 913515175. Cell Phone (+34) 669685429 Avenida Juan Andrés 60. Local 1 – Bajo Izquierdo 28035, Madrid (Spain) info@isco3.org www.isco3.org SOP: ISCO3/CLI/00/32

Version: 1

Date: 15/05/2016 Page 7 of 11

8.4 Preliminary operations

- The practitioner will be well trained in this method.
- Fill all medical records of the patient, get the informed consent (ISCO3/QAU/00/21) and the privacy consent.
- Make the appropriate diagnose and verify the indication and contraindication.
- Prepare the appropriate dose of ozone using and adequate device ISCO3/DEV/00/01.
- Ask to the patient to discover the affected area.
- Clean the area with antiseptic solution

8.5 Clinical evaluation

Follow the diagnostic and physical examination criteria to identify the target point.

8.6 Main procedure

- Apply ice spray as anesthetic.
- Infiltrate 0.5 mL of mepivacaine 2 % without epinephrine.
- Wait for three minutes.
- Infiltrate 10 mL (2.5 mL per point) of medical ozone at a concentration of 30 µg/N mL.
- Apply a massage in the treated area.

8.7 Alternatives

Not applicable.

8.8 Frequent side effects

Local pain. In case of side effects report the event using: ISCO3/REC/00/03 The ISCO3 Safety Information and Adverse Event Reporting Program Form.

8.9 Patients Follow-up

Check the patients every 15 days.



Tel/Fax (+34) 913515175. Cell Phone (+34) 669685429 Avenida Juan Andrés 60. Local 1 – Bajo Izquierdo 28035, Madrid (Spain) info@isco3.org www.isco3.org SOP: ISCO3/CLI/00/32

Version: 1

Date: 15/05/2016 Page 8 of 11

9. Contingencies; Corrective Actions

In case of incidental O₃ inhalation follow procedure ISCO3/CLI/00/01.

10. References

10.1 SOP References

ISCO3/DEV/00/01 Guidelines and Recommendations for Medical Professionals Planning to Acquire a Medical Ozone Generator.

ISCO3/QAU/01/03. Madrid Declaration on Ozone Therapy 2015-2020 Eng. Schwartz-Tapia A, Martínez-Sánchez G, Sabah F, Alvarado-Guémez F, Bazzano-Mastrelli N, Bikina O, Borroto-Rodrígez V, Cakir R, Clavo B, González-Sánchez E, Grechkanev G, Najm Dawood A H, Izzo A, Konrad H, Masini M, Peretiagyn S, Pereyra, V R, Ruiz Reyes D, Shallenberger F, Vongay V, Xirezhati A, Quintero-Marino, R. Madrid Declaration on Ozone Therapy. 2th ed. Madrid: ISCO3; ISBN 978-84-606-8312-4; 2015. 50 p.

ISCO3/QAU/00/21. Informed Consent Form in Ozone Therapy.

ISCO3/CLI/00/01. Fist Aids in ozone therapy (Inhalatory exposition and accidental over dose)

ISCO3/REC/00/03 The ISCO3 Safety Information and Adverse Event Reporting Program Form

10.2 Other References

- 1. López-Laserna Ruiz, Juan. «Results of Conservative Treatment of Tarsal Tunnel Syndrome: Medical Ozone Infiltration and Surgery.» En *Revista Española de Ozonoterapia*, 2:62-62. 2. Complutense University of Madrid, Spain: AEPROMO, 2012.
- 2. Fantino O. Role of ultrasound in posteromedial tarsal tunnel syndrome: 81 cases. J Ultrasound. 2014 Mar 28;17(2):99-112. doi: 10.1007/s40477-014-0082-9. eCollection 2014.
- 3. Bouysset M, Coury F, Labarre-Vila A, Damiano J, Gerbay B, Tebib J (2012) Conside rations sur le syndrome du canal tarsien poste rome dial et les formes apparente es (le sions du nerf tibial et de ses branches). Me d Chir Pied 28:69–72
- 4. Lau JT, Daniels TR (1999) Tarsal tunnel syndrome: a review of the literature. Foot Ankle Int 20:201–209
- 5. Demondion X (2011) Anatomie normale des nerfs du pied, les sie`ges du conflit. In: Le pied, GETROA-GEL OPUS XXXVIII. Sauramps Me´dical, Montpellier p 243–52



Tel/Fax (+34) 913515175. Cell Phone (+34) 669685429 Avenida Juan Andrés 60. Local 1 – Bajo Izquierdo 28035, Madrid (Spain) info@isco3.org www.isco3.org SOP: ISCO3/CLI/00/32

Version: 1

Date: 15/05/2016 Page 9 of 11

11. Documentation and Attachments

11.1 List of recommended medical disposables

Needle 27 G (0.4) or 30 G (0.3 mm) x 3/4 (20 mm). Siliconated Luer lock syringe of 5 mL

11.2 Proposal of Informed concert



Tarsal Tunnel

International Scientific Committee of

Ozone Therapy
Tel/Fax (+34) 913515175. Cell Phone (+34) 669685429
Avenida Juan Andrés 60. Local 1 – Bajo Izquierdo 28035,
Madrid (Spain) info@isco3.org www.isco3.org

SOP: ISCO3/CLI/00/32

© ISCO3. 2015

Version: 1

Date: 15/05/2016 Page 10 of 11

Informed Consent Form in Ozone Therapy in the treatment of tarsal tunnel

Mr./Miss.	Surname:	Name:				
Place of Birth:		Date of Birth (dd/mm/yy):	/ /			
Resident						
Identity Number		Phone				
Health care center:						
a) Pathology: tarsal tu	innel					
b) Therapeutic alterna steroidal anti-inflamma		resented by the patient: surgical inte	vention or injection with			
	treatment that you will apply (ex o reduce local pain and obtain ar	plain why and what you want to achi n anti-inflammatory effect.	eve): local injection of			
d) Procedure before a	pply the main treatment: clean the	ne affected area and application of lo	ocal cool spay			
e) Main Procedure (w	hat will be done and how long): I	ocal application of ozone for a few r	ninutes			
f) Possible treatments incident	or interventions that may be nec	cessary in addition to the main treatr	nent: first aids in case of			
g) Complications: loca	al reaction to ozone gas, erythem	na or local pain for a few minutes				
h) Adverse effects that	t may manifest after therapy: lov	v local pain.				
i) Therapy or direction	s you need to follow after the ma	ain intervention: follow-up every 15 d	lays, tree times			
The undersigned (taking into consideration as described above, with full awareness and freedom) DECLARES						
 Be fully aware, Having carefully read the entire document, That the doctor who carried out the treatment has explained everything to my full understanding of what has been stated in the document, To have fully understood the content of the document, Authorize the executor doctor to make the surgical / medical treatment described above, I can stop treatment at any time, What can be compensated as a result of the procedure if unforeseen or unexpected injuries was originate, Authorize from this moment the procedure described in item f). 						
Date (dd/mm/yy)	1 1	Patient signature* * Representative or guardian (if the	nation tides not coonerate or is a			
minor).		representative or guardian (if the	passes according cooperate or is a			
Declaration of t	he physician in charg	e to inform the patient.				
The undersigned Dr confirm and attest, by signing this document, which it, in my opinion, has been understand in full, point by point, by the patient.						
Date (dd/mm/yy)	1 1	Physician singnature*				
Date (dd/mm/yy) / / Physician singnature* * All previously reported herein provides a synthetic information about the procedure and its function does not replace the doctor / patient dialogue.						



International Scientific Committee of

Ozone Therapy
Tel/Fax (+34) 913515175. Cell Phone (+34) 669685429
Avenida Juan Andrés 60. Local 1 – Bajo Izquierdo 28035,
Madrid (Spain) info@isco3.org www.isco3.org

SOP: ISCO3/CLI/00/32

Version: 1

Date: 15/05/2016 Page 11 of 11

12. Change History

SOP no.	Effective Date	Significant Changes	Previous SOP no.
ISCO3/CLI/00/32	24/10/2015	Draft. Revised by Expert	First version

13. Document Records

	Name	Title	Signature	Date
Author	Juán López-Laserna Ruiz	External Expert ISCO3. M.D.		15/10/2015
Co. Authors / Reviewer	Gregorio Martínez-Sánchez	Elected president Ph.D.; Pharm. D.		15/05/2016
	Fadi Sabbah	Elected vice- president D.DS.		15/05/2016
	Adriana Schwartz	Elected secretary M.D.		15/05/2016
Authoriser / Approved	ISCO3 2015-2020 All members.			15/05/2016

© ISCO3. 2015 Tarsal Tunnel